

# Caso 15

---

Menino, 7 anos, dificuldade de marcha, Gowers positivo, pseudohipertrofia de panturrilha.

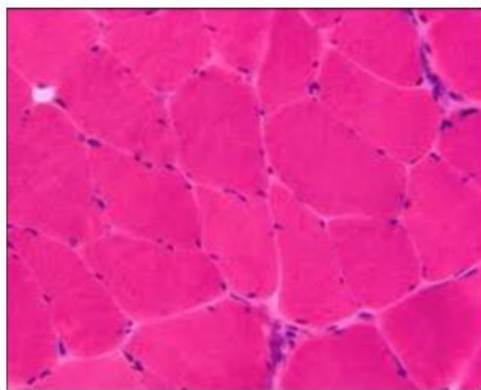

Normal

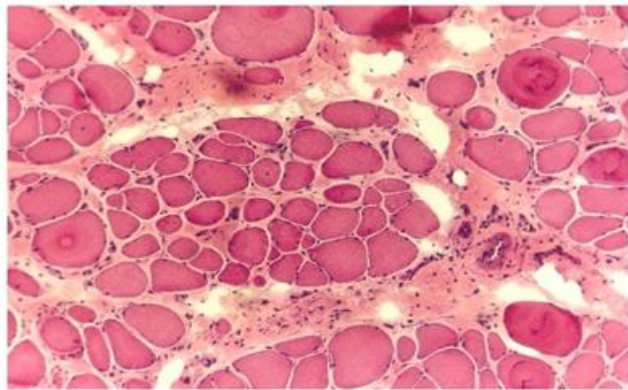

Paciente

Cortesia Dra. Umbertina Conti Reed

[ Resposta na próxima página ]

Resposta:

Distrofia muscular de Duchenne